

Otolaryngology online journal

ISSN: 2250-0359

Volume 3 Issue 2

Non recurrent laryngeal nerve with right aberrant subclavian artery in recurrent case of papillary carcinoma of thyroid: an interesting clinical entity.

Sudhir M Naik Purshottam Chavan Rajshekar Halkud Ashok M Shenoy Sumit gupta Latif zameer

Kidwai Memorial Institute of Oncology Bangalore

Abstract:

Background/objectives: A nonrecurrent laryngeal nerve is a rare anatomical variant and a routine preoperative imaging studies are not indicated. NRLN is related with absence of the brachiocephalic trunk and aberrant (mainly retroesophageal) course of the right subclavian artery which is evident on contrast enhanced CT scan of the chest. Case report: The patient presented with a swelling in the neck for 4 months which is slowly increasing in size. Patient gives history of a surgery done in the neck with an old midline suprasternal scar which was done 40 years earlier.laryngoscopic mirror examination was normal with moving vocal cords. Rest of the oral and oropharyngeal examination along with complete blood picture and biochemical investigations were normal. The patient was not a known diabetic or hypertensive.

Conclusion: Accurate knowledge of frequent variations of the nerve along with the non recurrent variant reduces the risk of intraoperative injury. A nonrecurrent laryngeal nerve(NRLN) is a rare anatomical variant and a routine preoperative imaging studies are not indicated. NRLN is related with absence of the brachiocephalic trunk and aberrant (mainly retroesophageal) course of the right subclavian artery which is evident on contrast enhanced CT scan of the chest.

Introduction:

Thyroid surgery is a common surgical procedure in the Indian subcontinent.^{1,2} Complications such as bleeding, hypoparathyroidism and recurrent laryngeal nerve(RLN) injury represent nearly half of all the complications of thyroid surgery.³⁻⁵ The nerve injury after thyroidectomy, although infrequent can jeopardize the quality of life.⁶ In addition to the hoarseness that occurs with unilateral RLN injury, bilateral RLN injury leads to dyspnea

and often life-threatening glottal obstruction.^{7,8} The nerve injuries are more during revision surgeries and advanced thyroid malignancies of the thyroid and vascular thyroid of Graves disease.^{9,10} Ensuring the integrity of the RLN is to always identify the nerve during all surgical procedure on thyroid and parathyroid glands.^{11,12} The RLN usually branches off the vagus and loops under the subclavian artery on the right and under the ligamentum arteriosum on the left innervating all the intrinsic laryngeal muscles except the cricothyroid muscle.¹³ The relative long course of the nerve in the neck makes the nerve vulnerable to iatrogenic injury in numerous procedures involving the cervical and upper thoracic regions.¹³ Accurate knowledge of frequent variations of the nerve along with the non recurrent variant reduces the risk of intraoperative injury.¹⁴ A nonrecurrent laryngeal nerve(NRLN) is a rare anatomical variant and a routine preoperative imaging studies are not indicated.¹⁴ NRLN is related with absence of the brachiocephalic trunk and aberrant (mainly retroesophageal) course of the right subclavian artery which is evident on contrast enhanced CT scan of the chest.¹⁴ High resolution ultrasonography of the neck can give an hint towards the variations of the nerve if particularly investigated.¹⁵ We report a case of NRLN in a 72 year old woman during total thyroidectomy and modified radical neck dissection done with diagnosis of papillary carcinoma of thyroid with neck metastasis.

Case Report:

The patient presented with a swelling in the neck for 4 months which is slowly increasing in size. Patient gives history of a surgery done in the neck with an old midline suprasternal scar which was done 40 years earlier.laryngoscopic mirror examinartion was normal with moving vocal cords. Rest of the oral and oropharyngeal examination along with complete blood picture and biochemical investigations were normal. The patient was not a known diabetic or hypertensive.(fig 1) T3 was 0.492ng/ml, T4 was 6.140μ g/dl and TSH was 5.4μ IU/ml.

On contrast enhanced CT a heterogeneously enhancing mass lesion at level II, III measuring 3.5x3 cm with multiple areas of necrosis seen. Superiorly extend to cricoids and inferiorly to left supraclavicular region. The lesion displacing the left IJV and carotid anteriorly and left EJV laterally. Both the thyroids, larynx, and pharynx were normal. A diagnosis of metastatic lymphadenopathy was done. (fig 2) On fine needle biopsy it was reported as metrastastic papillary carcinoma of the thyroid.

Echocardiography showed sclerotic aortic valve with mild aortic regurgitation, with normal cardiac chambers, with normal left ventricular function and no regional wall motion abnormalities. Total thyroidectomy was done with left modified neck dissection on the left side with the removal of the nodes and and sternomastoid muscle. (fig 3)The left recurrent larvngeal nerve was traced and saved. On the right a non recurrent laryngeal nerve was seen with its direct branch from the vagus at the level of the level of the isthmus entering the cricothyroid muscle 3 cm away from the vagus without a recurrent course. It was graded as right sided non recurrent laryngeal nerve of type Ia.(fig 4) The patient developed respiratory distress four hours after surgery and was intubated orally and extubated the next day. She was symptomless for 40 hoursand later developed stridor. She was relieved of the distresss by tracheostomy and an endoluminal bronchoscopy done and no major abnormalities were seen in the tracheal lumen. Post operative chest xrays and lateral soft tissue of the neck revealed normal neck anatomy but of CT chest an anomaly of aberrant right subclavian artery(arteria lusoria) coursing behind the esophagus was seen. (fig 5.6) The pathology was confirmed as papillary carcinoma of the thyroid and foci was seen in the thyroid tissue. The patient was sent for large dose iodine scan and radioablation was done. Histopathological examination revealed foci of papillary carcinoma of thyroid in the right lobe and rest of the left and right lobe shows hashimotos thyroiditis. Left sided lymph node mass shows a large lymphnode with metastasis of papillary carcinoma.(fig 7) Rest of the 11 lymph nodes show reactive changes.

Discussion:

Steadman in 1823 reported the first case of NRLN and its clinical importance during surgery was reported in early 1920s.14 In 1935, Berlin reported this anomaly on the left side.¹⁶ RLN is the nerve of the sixth branchial arch and associated with sixth arch arteries with the ventral branches form the pulmonary arteries.¹⁴ The right subclavian artery and the aortic arch on the left is formed by the fourth arch arteries while the dorsal branches of the fifth and sixth arteries disappear.¹⁴ So the recurrent laryngeal nerve on the right arches the right subclavian arising from the fourth arch while itself being a nerve of the sixth arch which explains the variation.¹⁷

Rarely the fourth arch artery on the right disappears and so the right subclavian originates directly from the aortic arch.¹⁴ In such cases the aberrant right subclavian traverses behind the esophagus in 85% cases, between the esophagus and trachea in 15% and infront of the trachea in 5% of the cases.¹⁴ This variation is known as arteria lusoria.^{15,16,18,19}

Three types of NRLN have been described in literature, type IA: the nerve has a straight course at the level of superior thyroid pedicle, type IB: (most common) the nerve runs transversely at the level of isthmus, type II: nerve has a downward course and loops upwards before reaching trachea esophageal groove.²⁰ True NRLN are associated with arteria lusoria on the right, and the nerve should be traced to it attachment to the vagus as a branch of the sympathetic trunk as part of the sympathetic-recurrent laryngeal anastomotic branches mimicks the same.²¹

NRLN have a variable incidence ranging from 0-3.9%.22,23 Henry et al reported an incidence of 0.54% (17 cases in 3098) on the right side and 0.07% on the left (2 cases in 2846) when compared to the worldwide incidence of 0.32%.²⁴ The common consensus on the anomaly is the presence of the vascular defect called arteria lusoria where the fourthright aortic arch is abnormally absorbed and the vessel fails to drag the right recurrent laryngeal nerve caudally when the cardia descends and neck elongates during embryonic development.^{25,26} The incidence of arteria lusoria globally is 0.5 to 2% and is defined as the right subclavian artery arising as a branch of normal aortic arch and passing upward to the right behind the esophagus.²⁷ The anomaly is usually asymptomatic but sometimes presents as dysphagia called as dysphagia lusoria due to aterial tortousity or premature arteriosclerosis and a rarely an aneurysm is seen.²⁷ On the left side NRLN is seen in cases

of dextrocardia.²⁷

Pre-operative diagnosis of a NRLN is difficult using Computerised tomography (CT) scan or magnetic resonance imaging (MRI) but visualising the coexisting arterial anomaly arteria lusoria gives a lead to possible diagnosis.²⁸ The anatomical variations of RLN have been associated with iatrogenic nerve injuries especially NRLN but no added reports have confirmed that the preoperative diagnosis of arteria lusoria have reduced the risks during surgery. ²⁹ Incidences of RLN injuries during thyroid surgeries worldwide is around 1-2% and the total thyroidectomies have replaced other conservative procedures for thyroid malignancies.³⁰

The nerve injuries are minimal with expertise and less with capsular dissection for benign diseases compared to lateral dissection for malignant diseases.³¹ The nerve injury manifests as irregular hoarseness and can be better avoided by identifying and carefully tracing the path of the recurrent nerve. ³² Factors affecting the injuries are surgeon's expertise, histopathologic diagnosis, previous thyroid surgeries, technique adapted and anatomical variations.³³ The nerve can be injured in various ways like partial transection, traction, rough handling, contusion, crush, burn, clamping, misplaced ligature, and compromised blood supply.^{34,35} The vocal folds do not approximate each other in unilateral injuries and traction injuries to the axons lasts for six months while transaction of the nerve due to cutting ligature or cauterization lasts more than 6 months.^{34,35} Bilateral RLN injuries leads to severe airway compromise warranting an emergency

tracheostomy.³⁰ The upper 2 tracheal rings is the area where the RLN is frequently damaged as the nerve is close to the thyroid lobe in the area of the Berry's ligament.^{34,35} Dissection of the RLN and preserving it alll along the course is advised even no significant reduction in damage rates has been reported by doing it.³⁰

Hazem et al reported favourable results with complete dissection of the nerve and rationalized it as "total dissection of the recurrent nerve over its entire cervical course precludes an incorrect alignment."³⁰ They reported 7.6% RLN injury with nerve not dissected and significantly lesser with complete dissection where verifying its anatomic integrity and extra-laryngeal ramifications is possible.³⁰

The RLN injury rates worldwide on complete dissection and identification is 0 - 2.1%, while in revision cases its higher upto 2-12% and marginally higher if the nerve is not dissected at all.³⁰ The use of nerve monitoring devices during surgery detecting vocal cord movement when the recurrent laryngeal nerve is stimulated has not decreased the RLN injury rates as it is already less with meticulous dissection.³⁶ RLN injury are higher duringthyroidectomies for thyroid carcinoma, hyperthyroid (toxic) goiter and recurrent goiter cases as nerve identification and hemostasis are difficult here.³⁶ Post operative adhesions, anatomical displacements and neo-vasculraization of the gland makes the nerve more vulnerable in revision surgeries.³⁶ Echternach et al reported more intubation related laryngeal injuries than due to nerve injuries of larynx during thyroid surgeries.³⁷ Nerve identification and subtotal excision has no role in present day thyroid surgeries.^{33,34,35}

Conclusion:

Accurate knowledge of frequent variations of the nerve along with the non recurrent variant reduces the risk of intraoperative injury. A nonrecurrent laryngeal nerve(NRLN) is a rare anatomical variant and a routine preoperative imaging studies are not indicated. NRLN is related with absence of the brachiocephalic trunk and aberrant (mainly retroesophageal) course of the right subclavian artery which is evident on contrast enhanced CT scan of the chest.

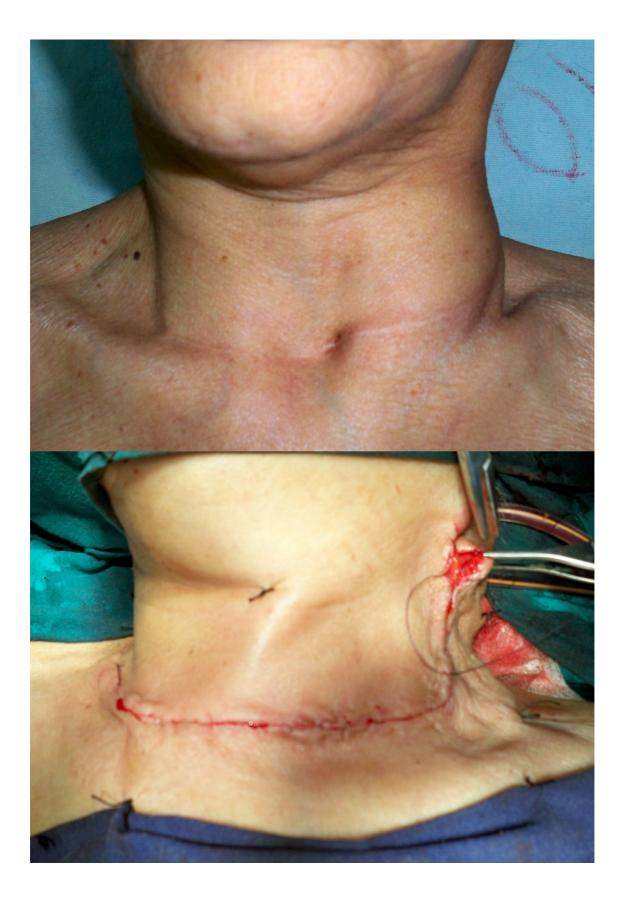

Fig 1 Scar of previous surgery in the neck

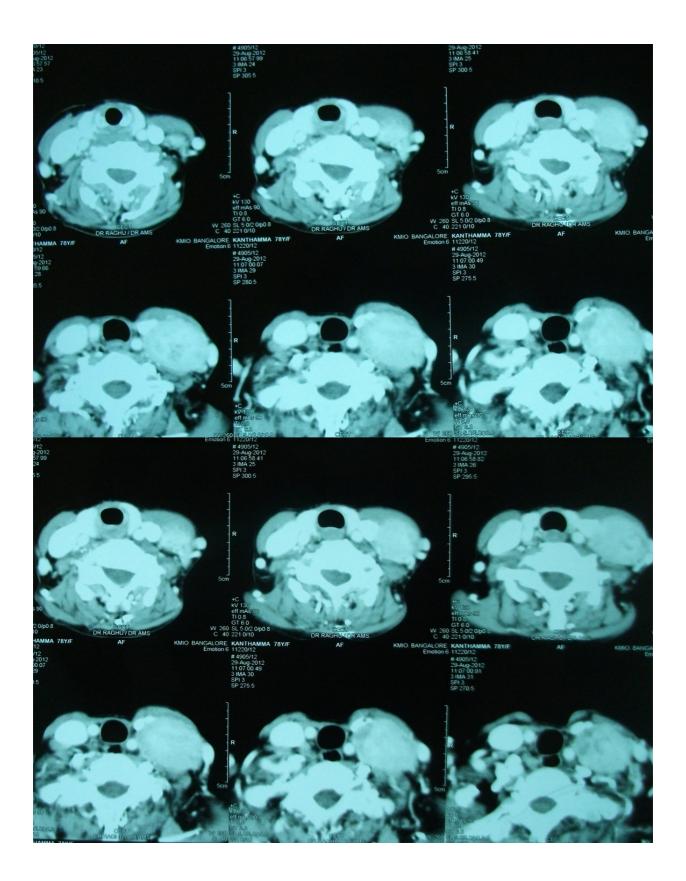

Fig 2 Axial CT scan showing (L) level IV lymph node masswith a small thyroid

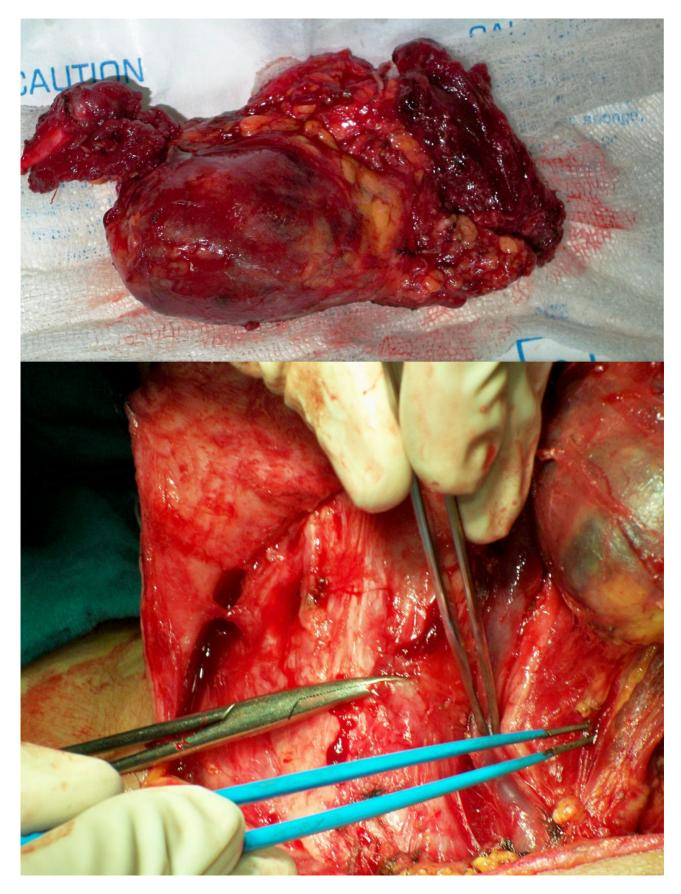

Fig 3 Left modified radical neck dissection with specimen

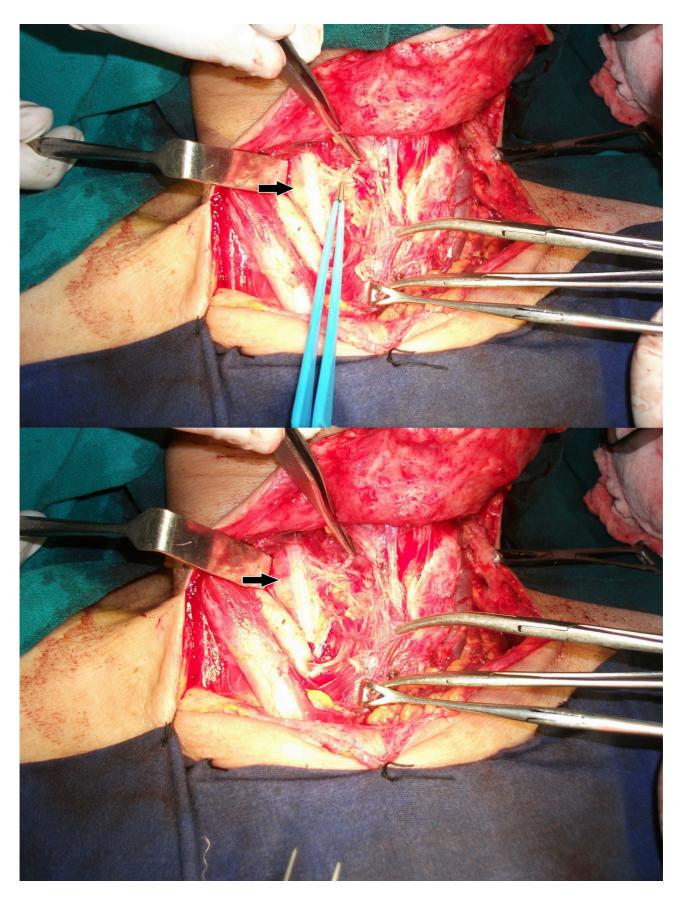

Fig 4 Type Ia NRLN branching directly from the (R) vagus

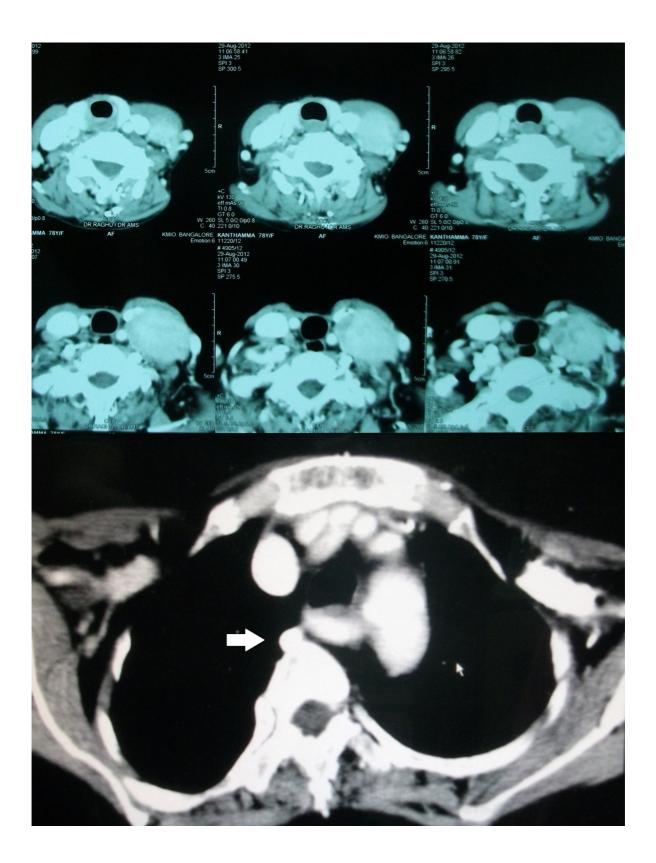

Fig 5 CT scan of chest reviewed with arteria lusoria

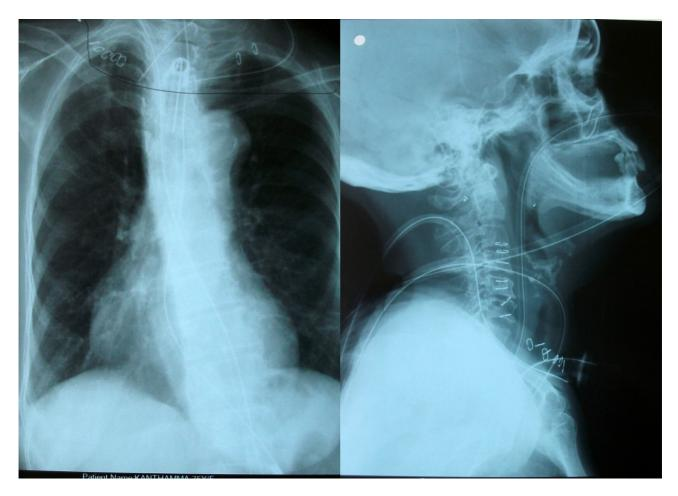

Fig 6 Post operative chest and neck evaluation being normal.

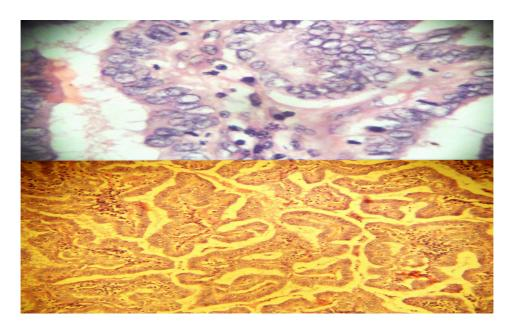

Fig 7 The node showing papillary carcinoma in low and high magnification

References:

 Al-Sobhi SS. The current pattern of thyroid surgery in Saudi Arabia and how to improve it. Ann Saudi Med 2002 May-Jul;22(3-4):256-257.
 Bakhsh KA, Galal HM, Lufti SA. Thyroid surgery experience of King Saud Hospital, Unaizah, Al-Qassim. Saudi Med J 2000 Nov;21(11):1088-1090.

3. Ready AR, Barnes AD. Complications of thyroidectomy. Br J Surg 1994 Nov;81(11):1555-1556.

4. Friedrich T, Steinert M, Keitel R, Sattler B, Schönfelder M. The incidence of recurrent laryngeal nerve lesions after thyroid surgery: a retrospective analysis. Zentralbl Chir 1998;123:25-29.

5. Gonçalves Filho J, Kowalski LP. Surgical complications after thyroid surgery performed in a cancer hospital. Otolaryngol Head Neck Surg 2005 Mar;132(3):490-494.

6. Bergamaschi R, Becouarn G, Ronceray J, Arnaud JP. Morbidity of thyroid surgery. Am J Surg 1998 Jul;176(1):71-75.

7. Jatzko GR, Lisborg PH, Müller MG, Wette VM. Recurrent nerve palsy after thyroid operations–principal nerve identification and a literature review. Surgery 1994 Feb;115(2):139-144.

8. Fewins J, Simpson CB, Miller FR. Complications of thyroid and parathyroid surgery. Otolaryngol Clin North Am 2003 Feb;36(1):189-206.

9. Hisham AN, Lukman MR. Recurrent laryngeal nerve in thyroid surgery: a critical appraisal. ANZ J Surg 2002 Dec;72(12):887-889. 10.Kasemsuwaran L, Nubthuenetr SJ. Recurrent laryngeal nerve paresis: a complication of thyroidectomy. Otorhinolaryngology 1997;26:365-367.

11.Sosa JA, Bowman HM, Tielsch JM, Powe NR, Gordon TA, Udelsman R. The importance of surgeon experience for clinical and economic outcomes from thyroidectomy. Ann Surg 1998 Sep;228(3):320-330.
12. Lamadé W, Renz K, Willeke F, Klar E, Herfarth C. Effect of training on the incidence of nerve damage in thyroid surgery. Br J Surg 1999

Mar;86(3):388-391.

13.Khaki AA, Tubbs RS, Shoja MM, Zarrintan S: An unusual course of the left recurrent laryngeal nerve. Clin Anat 2007, 20:344-346.

14.JP O'Neill, JL Femina, Dennis Kraus, AR Shaha: The Nonrecurrent Laryngeal Nerve in Thyroid Surgery: World Journal of Endocrine Surgery, Jan-Apr 2011;3(1):1-2.

15. Proye C, Dumont HG, Depadt G, et al. The non-recurrent laryngeal nerve: A danger in thyroid surgery. Ann Chir 1982;36,454-58.

16.Page C, Monet P, Peltier J, Bonnaire B, Strunski V. Nonrecurrent laryngeal nerve related to thyroid surgery: Report of three cases. The Journal of Laryngology and Otology 2008;122:757-61.

17.O'Neill JP, Fenton JE. The recurrent laryngeal nerve in thyroid surgery. Surgeon 2008;6:373-77.

18.Defechereux T, Albert V, Alexandre J, et al. The inferior non-recurrent laryngeal nerve: A major surgical risk during thyroidectomy. Acta Chir Belg 2000;100:62-67.

19. Wijetilaka SE. Non-Recurrent laryngeal nerve. Br J Surg 1978;65: 179-

81.

20. Abboud Bassam, Aouad Rony. Nonrecurrent inferior laryngeal nerve in thyroid surgery: Report of three cases and review of the literature. The Journal of Laryngology and Otology 2004; 118:139-42.

21.Raffaelli M, Iacobone M, Henry JF. The false non-recurrent inferior laryngeal nerve. Surgery 2000;128:1082-87.

22.Lee MS, Lee UY, Lee JH, Han SH: Relative direction and position of recurrent laryngeal nerve for anatomical configuration. Surg Radiol Anat 2009, 31:649-655.

23. Arantes AGS, Rubinstein F, Oliveira R: Anatomia microcirúrgica do nervo laríngeo recorrente: aplicações no acesso cirúrgico anterior à coluna cervical. Arq Neuro Psiquiatr 2004, 62:5.

24.Henry JF, Audiffrit J, Plan M: The nonrecurent inferior laryngeal nerve. A propos of 19 cases including 2 on the left side. J Chir (Paris) 1985, 122:7.

25. Avisse C, Marcus C, Delattre JF, Cailliez-Tomasi JP, Palot JP, Ladam-Marcus V, Menanteau B, Flament JB: Right nonrecurrent inferior laryngeal nerve and arteria lusoria: the diagnostic and therapeutic implications of an anatomic anomaly. Review of 17 cases. Surg Radiol Anat 1998, 20:227-232.

26.Defechereux T, Albert V, Alexandre J, Bonnet P, Hamoir E, Meurisse M: The inferior non recurrent laryngeal nerve: a major surgical risk during thyroidectomy. Acta Chir Belg 2000, 100:62-67.

27.Attmann T, Brandt M, Muller-Hulsbeck S, Cremer J: Two-stage surgical and endovascular treatment of an aneurysmal aberrant right subclavian (Lusoria) artery. Eur J Cardiothorac Surg 2005, 27:1125-1127.

28.Schneider J, Baier R, Dinges C, Unger F: Retroesophageal right subclavian artery (lusoria) as origin of traumatic aortic rupture. Eur J Cardiothorac Surg 2007, 32:385-387.

29.Casella C, Pata G, Nascimbeni R, Mittempergher F, Salerni B: Does extralaryngeal branching have an impact on the rate of postoperative transient or permanent recurrent laryngeal nerve palsy? World J Surg 2009, 33:261-265.

30.HM. Zakaria, Al Awad Kreedes, A Mohsin, Al-Mulhim, Al-Sharway, M Hadi, A Sayyah: Recurrent Laryngeal Nerve Injury in Thyroid Surgery: Oman Medical Journal (2011) Vol. 26, No. 1: 34-38.

31.Delbridge L. Total thyroidectomy: the evolution of surgical technique. *ANZ J Surg 2003 Sep;73(9):761-768.*

32. Chaudhary IA, Samiullah MR, Masood R, Majrooh MA, Mallhi

AA. Recurrent laryngeal nerve injury: an experience with 310

thyroidectomies. J Ayub Med Coll Abbottabad 2007 Jul-Sep;19(3):46-50.

33.Aytac B, Karamercan A. Recurrent laryngeal nerve injury and preservation in thyroidectomy. Saudi Med J 2005 Nov;26(11):1746-1749.

34.Rice DH, Cone-Wesson B. Intraoperative recurrent laryngeal nerve monitoring. Otolaryngol Head Neck Surg 1991 Sep;105(3):372-375.35.Eisele DW. Intraoperative electrophysiologic monitoring of the

recurrent laryngeal nerve. Laryngoscope 1996 Apr;106(4):443-449. 36.Wheeler MH. Thyroid surgery and the recurrent laryngeal nerve. Br J Surg 1999 Mar;86(3):291-292. 37.Echternach M, Maurer CA, Mencke T, Schilling M, Verse T, Richter B. Laryngeal complications after thyroidectomy: is it always the surgeon? Arch Surg 2009 Feb;144(2):149-153, discussion 153.